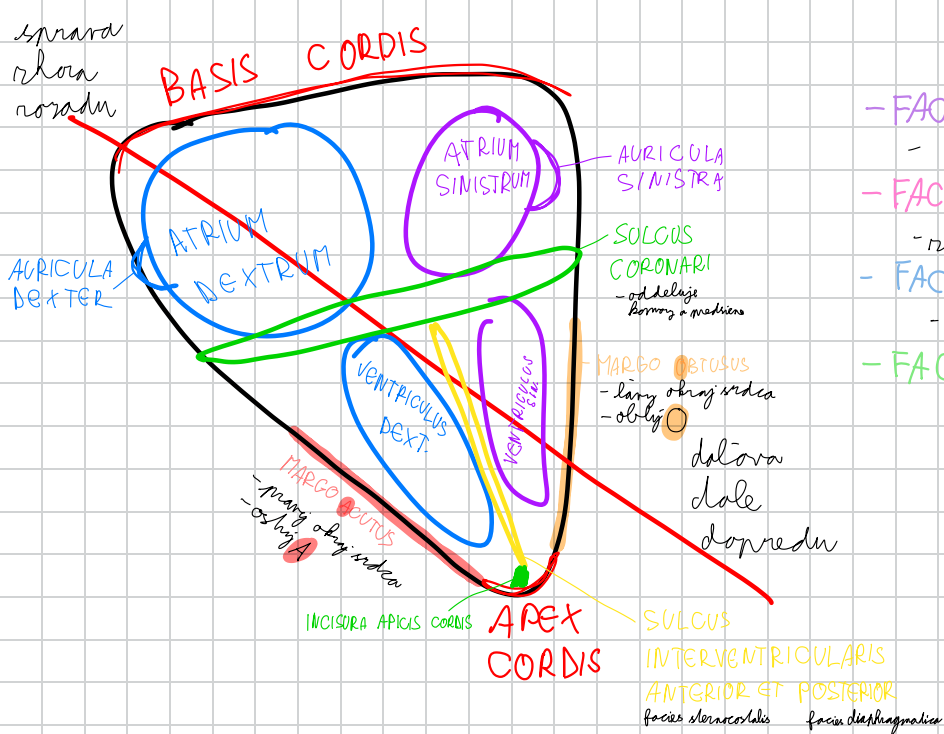
- **FACIES STERNOCOSTALIS** - anterior
 - V.D., V.S., A.D. - amicala
- **FACIES DIAPHRAGMATICA** - inferior
 - radna slomy V.D. a V.S.
- **FACIES PULMONALIS** - sinister
 - podminuje impresio cardiaca, bok V.S.
- **FACIES VERTEBRALIS** - posterior

ATRIVM DEXTRUM



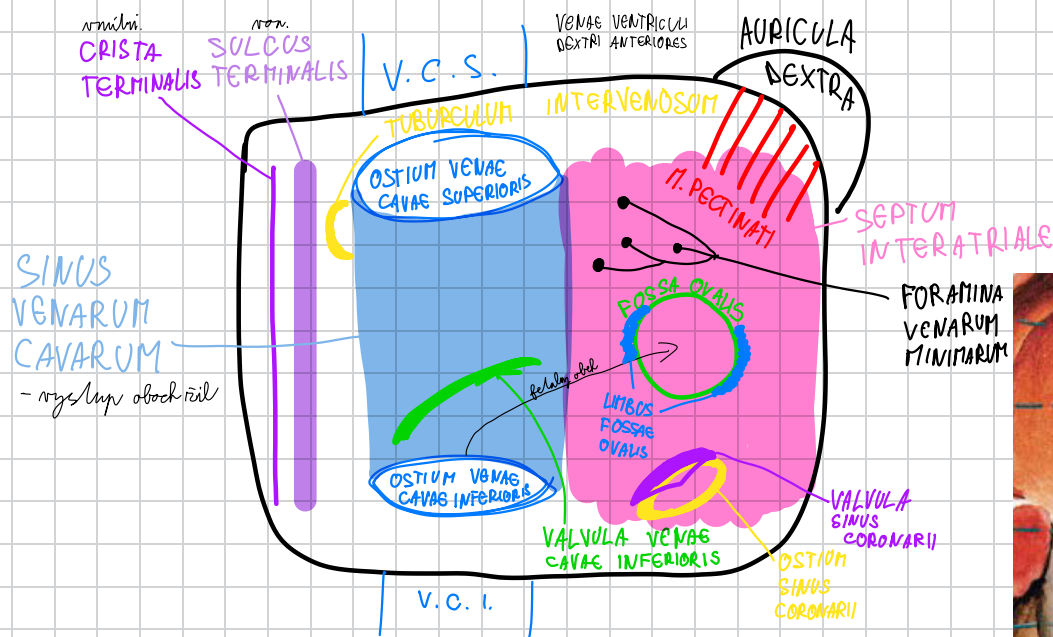

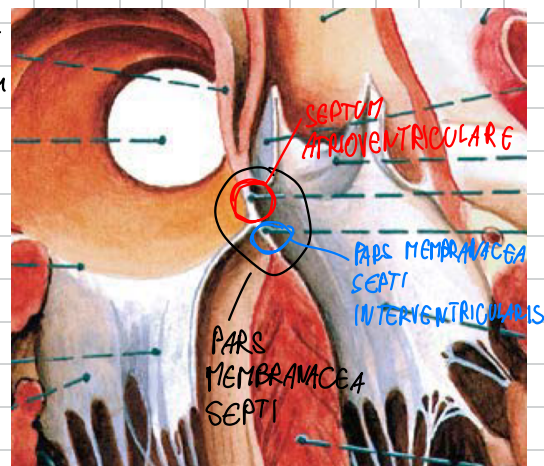

VENTRICULUS DEXTER



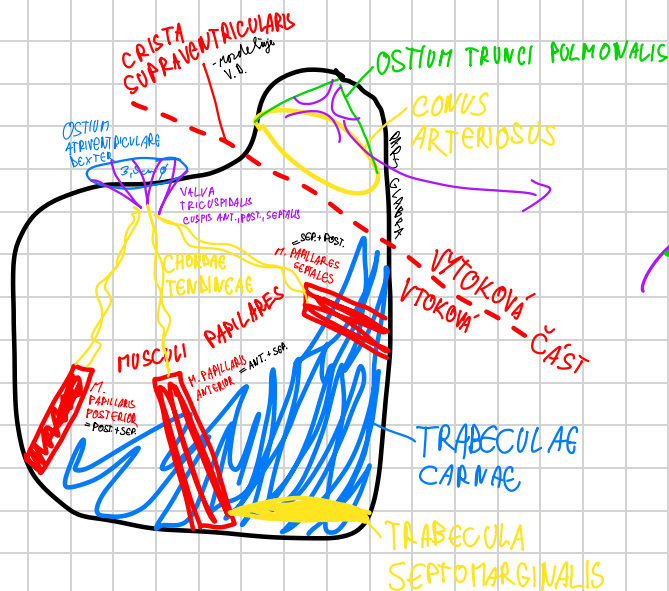

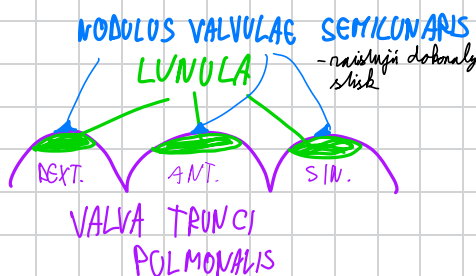

ATRIUM SINISTRUM



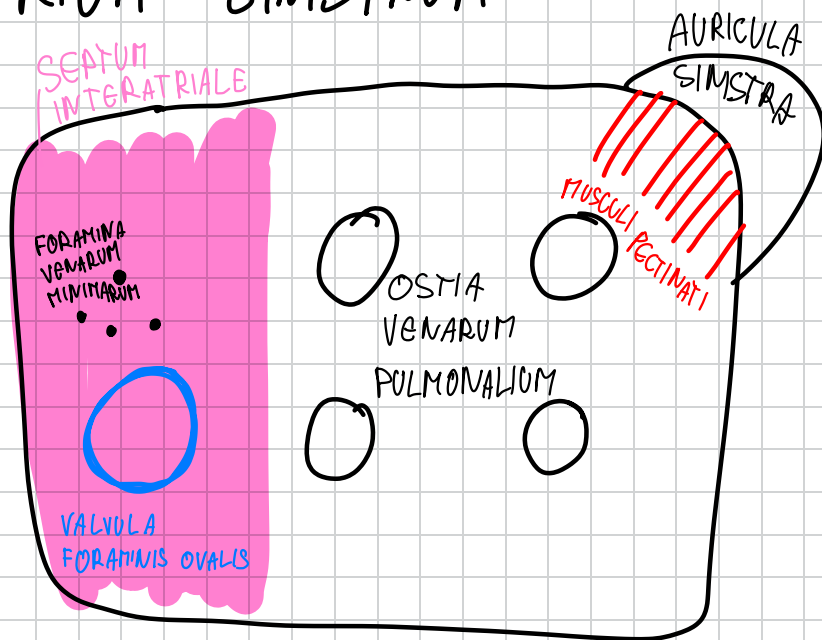

VENTRICULUS SINISTER



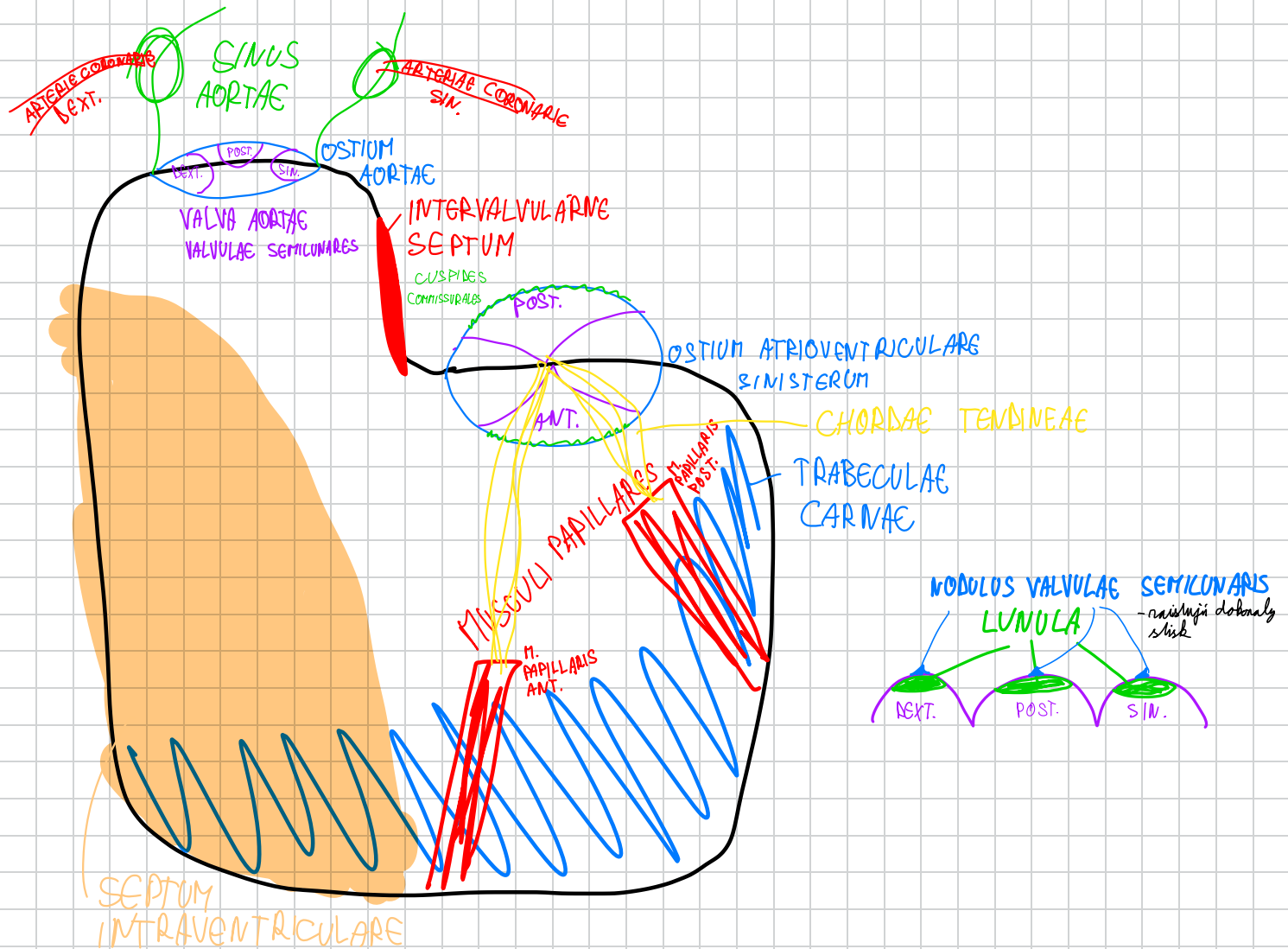

ENDOKARD

CHLOPNE = ploché duplikáty endokardu

VALVA TRICUSPIDALIS



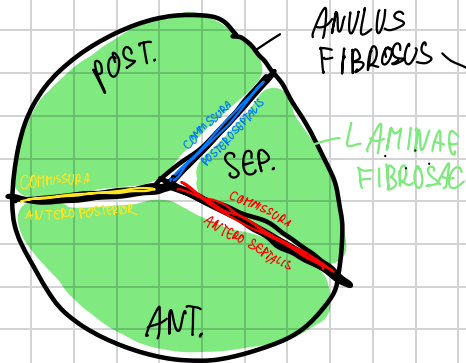

VALVA BICUSPIDALIS



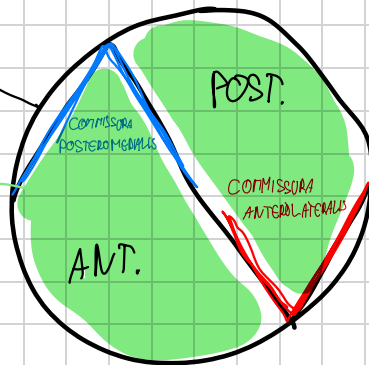

SRDEČNÍ SKELET

